Nudi

Wound healing

SCIENCE FOR EVERY SPECIES

EQUINE CASE SERIES / 05

Charley McColough BVetMed, Whetstone Equine

PATIENT

18-year-old Warmblood gelding | Dressage

OBSERVATION

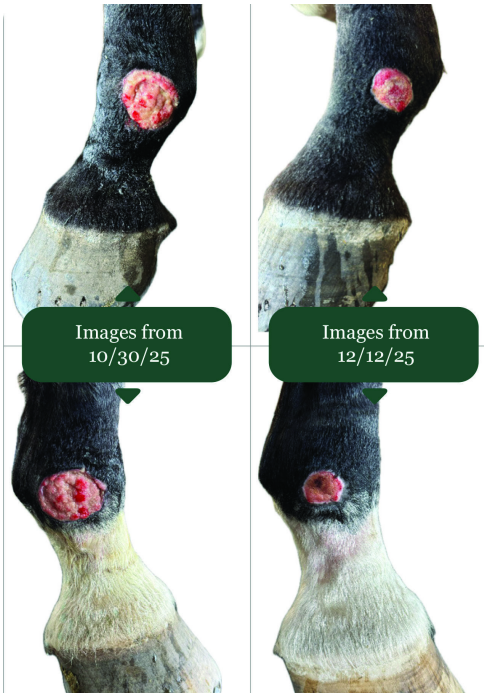
40-day course

THE CASE

The patient had persistent, non-healing wounds over the lateral aspect of both front fetlocks.

REPORTED CARE

Prior treatment included surgical debridement on September 4 and October 23, 2025; antibiotics; Phovia fluorescent light therapy; consistent bandaging; and multiple topical creams, with minimal improvement. Daily subcutaneous BPC-157/TB-500 began October 30, 2025.



Front fetlock wounds photographed October 30 and December 12, 2025.

REPORTED OUTCOME

During the 40-day course, the clinician reported marked improvement in wound size, granulation tissue uniformity, discharge quantity and swelling.

Individual case report. Concurrent treatments were used; these observations do not establish efficacy or predict other patients' outcomes.

Nudi

EXPLORE THE CLINICAL LIBRARY

Scan for the research, case reports and resources behind the conversation.